

ORIGINAL

A phase I clinical trial for [¹³¹I]meta-iodobenzylguanidine therapy in patients with refractory pheochromocytoma and paraganglioma : a study protocol

Anri Inaki¹, Kenichi Yoshimura², Toshinori Murayama³, Yasuhito Imai⁴, Yoshikazu Kuribayashi⁵, Tetsuya Higuchi⁶, Megumi Jingui⁷, Tohru Shiga⁸, and Seigo Kinuya¹

¹Department of Nuclear Medicine, Faculty of Medicine, Institute of Medical, Pharmaceutical and Health Sciences, Kanazawa University, Ishikawa, Japan, ²Department of Biostatistics, Innovative Clinical Research Center, Kanazawa University Hospital, Ishikawa Japan, ³Department of Clinical Development, Kanazawa University Hospital, Ishikawa, Japan, ⁴Department of Data Center, Innovative Clinical Research Center, Kanazawa University Hospital, Ishikawa, Japan, ⁵Department of Monitoring and Auditing in Clinical Trials, Innovative Clinical Research Center, Kanazawa University Hospital, Ishikawa, Japan ⁶Department of Diagnostic Radiology and Nuclear Medicine, Gunma University Graduate School of Medicine, Gunma, Japan ⁷Department of Radiology, Kagoshima University Graduate School of Medical and Dental Sciences, Kagoshima, Japan ⁸Department of Nuclear Medicine, Hokkaido University, Hokkaido, Japan

Abstract : *Objective* Pheochromocytoma and paraganglioma (PPGLs) are rare neuroendocrine tumors derived from the adrenal medulla or extra-adrenal paraganglioma from extra-adrenal chromaffin tissue. Although malignant PPGLs has miserable prognosis, the treatment strategy remains to be established. An internal radiation therapy using [¹³¹I]meta-iodobenzylguanidine (¹³¹I-mIBG) called MIBG therapy has been attempted as one of the systemic treatment of malignant PPGLs. The aim of this study is therefore to evaluate the safety and the efficacy of MIBG therapy for refractory PPGLs. *Methods* Patients with refractory PPGLs will be enrolled in this study. The total number of patients for registration is 20. The patients receive a fixed dose of 7,400 MBq of ¹³¹I-mIBG. Adverse events are surveyed during 20 weeks after ¹³¹I-mIBG injection and all severe adverse events will be documented and reported in detail in accordance with the Common Terminology Criteria for Adverse Events (CTCAE). Examination and imaging diagnosis are performed in 12 weeks after ¹³¹I-mIBG injection for the evaluation of therapeutic effect in accordance with the Response Evaluation in Solid Tumours (RECIST). *Conclusion* The current study is the first multi-institutional prospective study of MIBG therapy and thereby will play a significant role in improving the patients' prognosis of refractory PPGLs. *J. Med. Invest.* 64 : 205-209, August, 2017

Keywords : Pheochromocytoma, Paraganglioma, ¹³¹I-mIBG, Prospective study protocol

MAIN DOCUMENT

Background

Pheochromocytoma and paraganglioma (PPGLs) are rare tumors genealogically derived from neural crest cells which develop sympathetic and parasympathetic nervous system. The World Health Organization (WHO) classification defines pheochromocytoma as the tumor arising from the adrenal medulla and extra-adrenal paraganglioma from extra-adrenal chromaffin tissue. Malignant PPGLs are commonly defined as the tumor with metastatic lesion. The incidence of PPGLs is 2 to 8 per million persons per year and malignant PPGLs occur in 10% to 30% of all PPGLs cases (1, 2). The gold standard of treatment strategy for non-malignant PPGLs is surgical resection and the 5-year survival rate is estimated at approximately 90% (3). However, around 10% of the patients with successful surgical resection develop a recurrence and 50% of them have distant metastasis (4, 5). Once distant metastasis at initial diagnosis or re-staging is detected, the 5-year survival rate is reduced to 40% to 50% (6-8). Although the treatment strategy for malignant PPGLs remains to be established, some systemic treatments have been attempted. Among the systemic treatments, chemotherapy using cyclophosphamide, vincristine and dacarbazine called CVD

therapy and internal radiation therapy using [¹³¹I]meta-iodobenzylguanidine (¹³¹I-mIBG) called MIBG therapy have been attempted so widely that meta-analyses of these treatments were reported. The meta-analysis of CVD therapy showed that the rate of complete response, partial response and stable disease on imaging were 4%, 37% and 14%, respectively (9).

¹³¹I-mIBG is a radioactive agent with high-energy beta-ray emission first developed by Wieland and Sisson et al. in 1979 (10). It is specifically taken up through its neuronal uptake-1 receptor to tumor cells derived from such neural crest cells as pheochromocytoma, medullary thyroid cancer and neuroblastoma, which leads to anticancer effect to these tumors. Therefore, MIBG therapy has been attempted to treat such neuroendocrine tumors as PPGLs, medullary thyroid carcinoma and neuroblastoma (11-13). For malignant PPGLs, a meta-analysis of retrospective studies reported that the response rate on imaging and in hormonal examination was 0-83% and 20-100%, respectively (14). However, no prospective studies have been performed yet because of the extremely low incidence of malignant PPGLs.

In accordance with these studies, our institutes have performed MIBG therapy since early 21st century and 5 institutes including us can perform MIBG therapy in Japan at present. In this result, on the Advanced Medical Care Committee sponsored by Japanese Ministry of Health, Labour and Welfare held on November 2013, ¹³¹I-mIBG was promoted to an anticancer drug which should be developed with high medical needs. Therefore, MIBG therapy for the patients with PPGLs was authorized as one of the Japanese Advanced Medical Care Program B with high medical needs.

Received for publication February 28, 2017 ; accepted March 20, 2017.

Address correspondence and reprint requests to Anri Inaki Department of Nuclear Medicine, Faculty of Medicine, Institute of Medical, Pharmaceutical and Health Sciences, Kanazawa University, 13-1 Takaramachi, Kanazawa, Japan and Fax : +81-76-234-4257.

Therefore, we aim in this study to establish the protocol of prospective clinical trial of MIBG therapy ahead of sponsor initiated clinical trial and to demonstrate the safety and the efficacy of MIBG therapy for the patients with refractory PPGLs.

METHODS AND DESIGN

Study outline

The diagram of the study process is shown in Figure 1. Patients with refractory PPGLs are enrolled in this study. After screened in accordance with both inclusion and exclusion criteria, the registered patients receive a fixed dose of 7,400 MBq of ^{131}I -mIBG. The occurrence of adverse events is surveyed during 20 weeks after ^{131}I -mIBG injection and all severe adverse events will be documented and reported in detail. Both examination and imaging diagnosis are performed in 12 weeks after ^{131}I -mIBG injection for the evaluation of therapeutic effect. The next course will be performed when neither severe adverse reactions nor progression of disease is found in the previous course.

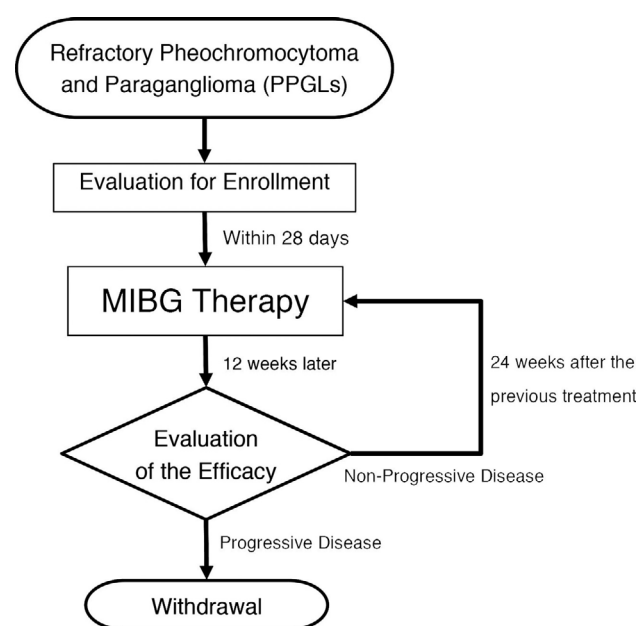

Figure 1.
Study Procedure of this study.

Purpose

The primary objective is to evaluate the safety and the efficacy of MIBG therapy for refractory PPGLs which have no conventional treatments.

Study design

This study is an open-label, multi-institutional single arm clinical trial, in which participating institutions include 4 specialized centers in Japan of January 2017. Participating institutions are listed in Appendix 1.

Ethical considerations and registration

This study is conducted in accordance with the International Committee for Harmonization Good Clinical Practice (ICH-GCP) guideline and the Declaration of Helsinki. The study protocol was approved by the institutional review board of all participating institutions. Informed consent will be provided for all patients before registration. This study was registered with UMIN clinical Trials Registry (UMIN000018497).

Endpoint

The primary endpoint of this study is dose limiting toxicity (DLT). Toxicities will be graded according to the National Cancer Institute Common Terminology Criteria for Adverse Events (CTCAE) version 4.0. DLT is defined as follows ; grade ≥ 4 hematological toxicity ; grade ≥ 3 non-hematological toxicity except for grade 3 nausea, vomiting, anorexia and hypertension. DLT will be evaluated during first 12 weeks (84 days) after first mIBG injection.

The secondary endpoints are response rate by RECIST and by scintigraphic evaluation of MIBG, overall survival, progression-free survival, and adverse event/reaction.

Eligibility criteria

Inclusion criteria

Prior to enrollment in the study, patients must fulfill all of the following criteria : confirmed refractory PPGLs, which includes ^{123}I -mIBG-avid pheochromocytoma, paraganglioma, malignant pheochromocytoma, and malignant paraganglioma ; no prior history of surgical treatment and radical external irradiation ; Age 20 years or older ; Eastern Cooperative Oncology Group Performance Status of 0 to 2 or Karnofsky Performance Scale $\geq 80\%$; independent feeding, excretion and sleeping ; written informed consent ; having adequate bone marrow, liver, renal, and respiratory function as shown below.

- i) WBC $\geq 3,000/\text{mm}^3$.
- ii) Hb $\geq 9.0 \text{ g/dL}$
- iii) Platelets $\geq 100,000/\text{mm}^3$ without G-CSF.
- iv) eGFR $\geq 30 \text{ mL/min/1.73 m}^2$.
- v) AST $< 100 \text{ IU/L}$.
- vi) ALT $< 100 \text{ IU/L}$.
- vii) LDH $< 400 \text{ IU/L}$.
- viii) New York Heart Association (NYHA) Functional Classification class I or below.
- ix) HbA1c $< 8.0\%$
- x) Oxygen saturation $\geq 96\%$ at room air.

In this study, refractory PPGLs are defined as follows ; PPGLs with severe local invasion at initial diagnosis, malignant PPGLs with metastasis at initial diagnosis, PPGLs with local recurrence after surgical resection and malignant PPGLs with metastasis after surgical resection.

Exclusion criteria

Patients will be excluded for any of the following reasons : having malignancies of other histologies within 5 years except for thyroid medullary carcinoma with multiple endocrine neoplasia type 2, angioblastoma of retina with von Hippel-Lindau disease and neurofibroma with neurofibromatosis type 1 ; having history of tumor deterioration, CTCAE grade ≥ 2 non-hematologic toxicity, or grade ≥ 3 hematologic toxicity under the condition of MIBG therapy ; having any CTCAE grade ≥ 2 toxicity ; verified hepatitis B virus antigen or C virus antibody, or human immunodeficiency virus antibody positivity ; having any other infections currently treated ; episodes of severe symptoms due to uncontrollable increase of catecholamines, fatal arrhythmia or asystole ; diagnosed as uncontrollable symptomatic arrhythmia, thyroid dysfunction (hyperthyroidism or hypothyroidism), respiratory disease, or

all treated patients The DLT is summarized using the rate of occurrence. The CI of DLT rate is calculated using exact method based on binomial distribution.

RESULTS AND DISCUSSION

This is the first multi-institutional prospective study in Japan to evaluate the safety and the efficacy of MIBG therapy for ¹²³I-mIBG-avid refractory PPGLs, along with the standardized treatment protocol and the pre-specified follow-up schedule. Although some therapeutic strategies against malignant PPGLs have been suggested, prospective and systematic treatment protocols, let alone randomized controlled trials, were not established because of the extremely low incidence of PPGLs. Our study will play a significant role as a breakthrough of this problem in improving the prognosis of the patients with malignant PPGLs. Additionally, this study was performed in accordance with the Japanese Advanced Medical Care Program B ahead of sponsor initiated registration trial, which intend to rationalize application for approval in accordance with the Japanese Pharmaceutical and Medical Device Act.

In this study, we define the tumor satisfying these 2 conditions above as “refractory” PPGLs and eligible for this study. Although PPGLs with local invasion beyond surgical operation is commonly not included in malignant PPGLs according to diagnostic criteria, its clinical features and prognosis are considered to be similar to malignant PPGLs owing to incapability of curative treatment.

Previous retrospective studies revealed that the incidence of grade 3 or higher adverse reactions was quite low and grade 4 hematological toxicity had never occurred in the fixed dose of 7,400 MBq of ¹³¹I-mIBG (13, 17-22). However no prospective study for the evaluation of adverse reactions has been reported and therefore it is considered to be needed in order to demonstrate the safety of MIBG therapy.

DLT is defined as follows ; grade ≥4 hematological toxicity ; grade ≥3 non-hematological toxicity except for grade 3 nausea, vomiting, anorexia and hypertension. We excluded nausea from non-hematological toxicity. Considering the therapeutic effect to malignant tumor, nausea was one of the common adverse reactions in this therapy and therefore grade 3 nausea was concluded to be allowed. And furthermore, grade 3 of vomiting, anorexia and hypertension are also defined as acceptable on account of the same reason.

CONFLICT OF INTEREST

The current study has been supported by a grant from the Japan Agency for Medical Research and Development (AMED).

ACKNOWLEDGEMENT

The current work has been supported by a grant from the Japan Agency for Medical Research and Development (AMED).

REFERENCES

1. Lenders JW, Eisenhofer G, Mannelli M, Pacak K : Pheochromocytoma. *Lancet* 366(9486) : 665-75, 2005. doi : 10.1016/S0140-6736(05)67139-5. PubMed PMID : 16112304.
2. Kimura N, Takayanagi R, Takizawa N, Itagaki E, Katabami T, Kakoi N, et al : Pathological grading for predicting metastasis in pheochromocytoma and paraganglioma. *Endocrine-related cancer* 21(3) : 405-14, 2014. doi : 10.1530/ERC-13-0494. PubMed PMID : 24521857.
3. Plouin PF, Chatellier G, Fofol I, Corvol P : Tumor recurrence and hypertension persistence after successful pheochromocytoma operation. *Hypertension* 29(5) : 1133-9, 1997. PubMed PMID : 9149678.
4. van Heerden JA, Roland CF, Carney JA, Sheps SG, Grant CS : Long-term evaluation following resection of apparently benign pheochromocytoma(s)/paraganglioma(s). *World journal of surgery* 14(3) : 325-9, 1990. PubMed PMID : 1973322.
5. Amar L, Servais A, Gimenez-Roqueplo AP, Zinzindohoue F, Chatellier G, Plouin PF : Year of diagnosis, features at presentation, and risk of recurrence in patients with pheochromocytoma or secreting paraganglioma. *The Journal of clinical endocrinology and metabolism* 90(4) : 2110-6, 2005. doi : 10.1210/jc.2004-1398. PubMed PMID : 15644401.
6. Averbuch SD, Steakley CS, Young RC, Gelmann EP, Goldstein DS, Stull R, et al : Malignant pheochromocytoma : effective treatment with a combination of cyclophosphamide, vincristine, and dacarbazine. *Annals of internal medicine* 109(4) : 267-73, 1988. PubMed PMID : 3395037.
7. Eisenhofer G, Bornstein SR, Brouwers FM, Cheung NK, Dahia PL, de Krijger RR, et al : Malignant pheochromocytoma : current status and initiatives for future progress. *Endocrine-related cancer* 11(3) : 423-36, 2004. PubMed PMID : 15369446.
8. Hescot S, Leboulleux S, Amar L, Vezzosi D, Borget I, Bournaud-Salinas C, et al : One-year progression-free survival of therapy-naïve patients with malignant pheochromocytoma and paraganglioma. *The Journal of clinical endocrinology and metabolism* 98(10) : 4006-12, 2013. doi : 10.1210/jc.2013-1907. PubMed PMID : 23884775.
9. Niemeijer ND, Alblas G, van Hulsteijn LT, Dekkers OM, Corssmit EP : Chemotherapy with cyclophosphamide, vincristine and dacarbazine for malignant paraganglioma and pheochromocytoma : systematic review and meta-analysis. *Clinical endocrinology* 81(5) : 642-51, 2014. doi : 10.1111/cen.12542. PubMed PMID : 25041164.
10. Wieland DM, Swanson DP, Brown LE, Beierwaltes WH : Imaging the adrenal medulla with an I-131-labeled antiadrenergic agent. *J Nucl Med* 20(2) : 155-8, 1979. PubMed PMID : 430189.
11. Shapiro B : A review of the status of radio-iodinated-MIBG therapy for neuroendocrine tumors. *Int Med* 2 : 61-8, 1991.
12. Castellani MR, Chiti A, Seregini E, Bombardieri E : Role of ¹³¹I-metaiodobenzylguanidine (MIBG) in the treatment of neuroendocrine tumours. Experience of the National Cancer Institute of Milan. *The quarterly journal of nuclear medicine : official publication of the Italian Association of Nuclear Medicine* 44(1) : 77-87, 2000. PubMed PMID : 10932604.
13. Safford SD, Coleman RE, Gockerman JP, Moore J, Feldman JM, Leight GS, Jr., et al : Iodine-131 metaiodobenzylguanidine is an effective treatment for malignant pheochromocytoma and paraganglioma. *Surgery* 134(6) : 956-62, 2003. discussion 62-3. doi : 10.1016/S0039. PubMed PMID : 14668728.
14. van Hulsteijn LT, Niemeijer ND, Dekkers OM, Corssmit EP : (131)I-MIBG therapy for malignant paraganglioma and phaeochromocytoma : systematic review and meta-analysis. *Clinical endocrinology* 80(4) : 487-501, 2014. doi : 10.1111/cen.12341. PubMed PMID : 24118038.
15. Kinuya S, Yoshinaga K, Higuchi T, Jinguiji M, Kurihara H, Kawamoto H : Draft guidelines regarding appropriate use of I-MIBG radiotherapy for neuroendocrine tumors : Guideline Drafting Committee for Radiotherapy with I-MIBG, Committee for Nuclear Oncology and Immunology, The Japanese Society of Nuclear Medicine. *Ann Nucl Med* : 2015. doi : 10.1007/s12149-015-0960-z. PubMed PMID : 25773397.
16. Giammarile F, Chiti A, Lassmann M, Brans B, Flux G, Eanm :

- EANM procedure guidelines for ¹³¹I-meta-iodobenzylguanidine (¹³¹I-MIBG) therapy. *Eur J Nucl Med Mol Imaging* 35(5) : 1039-47, 2008. doi : 10.1007/s00259-008-0715-3. PubMed PMID : 18274745.
17. Loh KC, Fitzgerald PA, Matthay KK, Yeo PP, Price DC : The treatment of malignant pheochromocytoma with iodine-131 metaiodobenzylguanidine (¹³¹I-MIBG) : a comprehensive review of 116 reported patients. *Journal of endocrinological investigation* 20(11) : 648-58, 1997. PubMed PMID : 9492103.
 18. Mukherjee JJ, Kaltsas GA, Islam N, Plowman PN, Foley R, Hikmat J, et al : Treatment of metastatic carcinoid tumours, phaeochromocytoma, paraganglioma and medullary carcinoma of the thyroid with (¹³¹I)-meta-iodobenzylguanidine [¹³¹I-MIBG]. *Clinical endocrinology* 55(1) : 47-60, 2001. PubMed PMID : 11453952.
 19. Gedik GK, Hoefnagel CA, Bais E, Olmos RA : ¹³¹I-MIBG therapy in metastatic phaeochromocytoma and paraganglioma. *Eur J Nucl Med Mol Imaging* 35(4) : 725-33, 2008. doi : 10.1007/s00259-007-0652-6. PubMed PMID : 18071700.
 20. Castellani MR, Seghezzi S, Chiesa C, Aliberti GL, Maccauro M, Seregni E, et al : (¹³¹I)-MIBG treatment of pheochromocytoma : low versus intermediate activity regimens of therapy. *The quarterly journal of nuclear medicine and molecular imaging : official publication of the Italian Association of Nuclear Medicine* 54(1) : 100-13, 2010. PubMed PMID : 20168292.
 21. Yoshinaga K, Oriuchi N, Wakabayashi H, Tomiyama Y, Jinguiji M, Higuchi T, et al : Effects and safety of I-metaiodobenzylguanidine (MIBG) radiotherapy in malignant neuroendocrine tumors : Results from a multicenter observational registry. *Endocrine journal* : 2014. PubMed PMID : 25214026.
 22. Wakabayashi H, Taki J, Inaki A, Nakamura A, Kayano D, Fukuoka M, et al : Prognostic values of initial responses to low-dose (¹³¹I)-MIBG therapy in patients with malignant pheochromocytoma and paraganglioma. *Ann Nucl Med* 27(9) : 839-46, 2013. doi : 10.1007/s12149-013-0755-z. PubMed PMID : 23864328.