#### CASE REPORT



Check for updates

WILEY

# Dramatic response to immunochemotherapy followed by salvage surgery in an elderly lung cancer patient

Yoshio Okano<sup>1</sup> | Michihiro Kunishige<sup>1</sup> | Yoshihiro Kondo<sup>1</sup> | Naoki Kadota<sup>1</sup> | Atsushi Morishita<sup>2</sup> | Keishi Naruse<sup>3</sup> | Hisanori Machida<sup>1</sup> | Nobuo Hatakeyama<sup>1</sup> | Hiroyuki Hino<sup>2</sup> | Tsutomu Shinohara<sup>4</sup> | Shoji Sakiyama<sup>2</sup> | Eiji Takeuchi<sup>5</sup> ©

## Correspondence

Eiji Takeuchi, Department of Clinical Investigation, National Hospital Organization Kochi Hospital, 1-2-25 Asakuranishimachi, Kochi City, Kochi 780-8077, Japan. Email: eijitake1964@icloud.com

## **Abstract**

Immune checkpoint inhibitors (ICIs) have caused a paradigm shift in the treatment of lung cancer. Here, we encountered a case of inoperable locally advanced squamous cell carcinoma of the lung that became operable with pembrolizumab-based immunochemotherapy and achieved a pathological complete response. An 82-year-old man suspected of having lung cancer was referred to our hospital. The patient was clinically diagnosed with left upper lobe squamous cell carcinoma cT2aN3M0 c-stage IIIC. Immunostaining revealed the expression of programmed death-ligand 1 in 60% of tumor cells. The cancer cells disappeared after two cycles of chemotherapy with carboplatin and nanoparticle albumin-bound paclitaxel plus pembrolizumab. As the abnormal accumulation of <sup>18</sup>F-fluorodeoxyglucose (FDG) on FDG-positron emission tomography/computed tomography before chemotherapy almost disappeared after pembrolizumab-based immunochemotherapy, left upper lobectomy and lymph node dissection were performed. No cancer cells were pathologically detected from the resected tissue. Therefore, ICIs combined with chemotherapy may enable inoperable advanced lung cancer patients to undergo surgery and achieve a complete response.

#### KEYWORDS

advanced squamous cell carcinoma of the lung, immune checkpoint inhibitor, induction immunochemotherapy, pathological complete response

# **INTRODUCTION**

Immune checkpoint inhibitors (ICIs) have caused a paradigm shift in the treatment of lung cancer. The safety and efficacy of neoadjuvant ICIs alone and in combination with chemotherapy are currently being investigated. In addition, cases of inoperable advanced non-small cell lung cancer (NSCLC) that became operable with ICIs or ICIs in combination with chemotherapy and achieved a complete response (CR) have previously been reported. However, further research is needed on the combination of ICIs and chemotherapy as induction therapy for advanced NSCLC because their efficacy and safety have not yet been established.

Here, we encountered a case of inoperable locally advanced squamous cell carcinoma of the lung that became operable with pembrolizumab-based immunochemotherapy and achieved pathological CR. We herein present and describe this case.

# **CASE REPORT**

An 82-year-old man suspected of having lung cancer was referred to our hospital. He had no chief complaint with a medical history of gastric cancer 2 years previously, diabetes, hypertension, and dyslipidemia. He had smoked two packets of cigarettes per day for 50 years. His Eastern Cooperative Oncology Group performance status was 0. Blood tests showed elevated levels of carcinoembryonic antigen (5.9 ng/ml) and cytokeratin 19 fragments (36 ng/ml). The neutrophil-to-lymphocyte ratio was 2.3. A tumor was detected in the left upper lobe on chest X-ray (Figure 1a) and

This is an open access article under the terms of the Creative Commons Attribution License, which permits use, distribution and reproduction in any medium, provided the original work is properly cited.

© 2021 The Authors. Thoracic Cancer published by China Lung Oncology Group and John Wiley & Sons Australia, Ltd.

<sup>&</sup>lt;sup>1</sup>Department of Respiratory Medicine, National Hospital Organization Kochi Hospital, Kochi City, Japan

<sup>&</sup>lt;sup>2</sup>Department of Thoracic Surgery, National Hospital Organization Kochi Hospital, Kochi City, Japan

<sup>&</sup>lt;sup>3</sup>Department of Pathology, National Hospital Organization Kochi Hospital, Kochi City, Japan

<sup>&</sup>lt;sup>4</sup>Department of Community Medicine for Respirology, Graduate School of Biomedical Sciences, Tokushima University, Tokushima, Japan

<sup>&</sup>lt;sup>5</sup>Department of Clinical Investigation, National Hospital Organization Kochi Hospital, Kochi City, Japan

17597714, 2022, 3, Downloaded from https://onlinelibrary.wiley.com/doi/10.1111/1759-7714.14293 by Tokushima University, Wiley Online Library on [04/10/2023]. See the Terms and Conditions (https://onlinelibrary.wiley.com/ems-and-conditions) on Wiley Online Library for rules of use; OA articles are governed by the applicable Creative Commons Licross

FIGURE 1 (a) Chest X-ray before treatment. (b, c) Chest computed tomography (CT) before treatment. A 35 mm tumor was detected in the left upper lobe

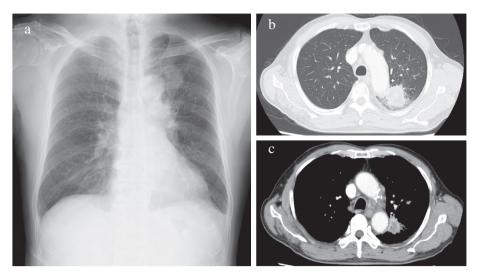

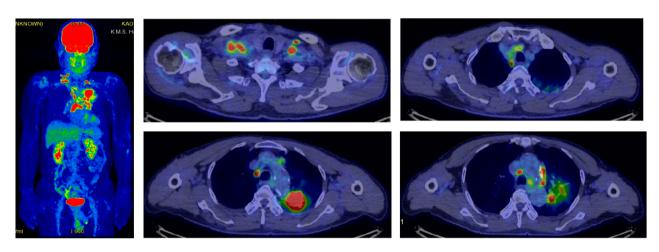

FIGURE 2 18F-fluorodeoxyglucose (FDG)-positron emission tomography/computed tomography (PET/CT) at pretreatment. An accumulation of FDG was observed in the left upper lobe (SUVmax: 15.1) and multiple lymph nodes. SUVmax: maximum standardized uptake value

contrast-enhanced computed tomography (CT) (Figure 1b,c). <sup>18</sup>F-fluorodeoxyglucose (FDG)-positron emission tomography/CT (PET/CT) showed a very high uptake of FDG in the left upper lobe (maximum standardized uptake value [SUVmax] of 15.1) and multiple lymph nodes (Figure 2). Transbronchial biopsy was performed and the sample obtained was histopathologically diagnosed as squamous cell carcinoma (Figure 3). Immunostaining revealed that programmed death-ligand 1 (PD-L1) was expressed on 60% of tumor cells (22C3 clones) (Figure 3). An Oncomine Dx target test was negative. No other distant metastases were detected, and the patient was clinically diagnosed with left upper lobe squamous cell carcinoma c-T2aN3M0 c-stage IIIC. Daily carboplatin combined with radiation therapy was considered, but abandoned due to concerns regarding the size of the irradiated area and the age of the patient. The patient looked younger than his calendar age, and we decided that pembrolizumab-based immunochemotherapy was feasible. Therefore, treatment with carboplatin (area under the plasma concentration-time curve 6, day 1) and nanoparticle albumin-bound paclitaxel (nab-PTX) (100 mg/m<sup>2</sup>, days 1, 8, and 15) plus pembrolizumab (200 mg/bodyweight, day 1) was initiated. Carboplatin and nab-PTX plus pembrolizumab were administered in two cycles. There were no adverse events of note. Contrast-enhanced CT showed that cancer cells had disappeared. The abnormal accumulation of FDG on FDG-PET/CT before chemotherapy had almost disappeared after immunochemotherapy (Figure 4). However, there was a possibility that microscopic cancer cells remained in the lungs and lymph nodes. After providing a sufficient explanation and obtaining consent from the patient himself and his family, left upper lobectomy and lymph node dissection were performed. No cancer cells were detected pathologically from the resected tissue. We considered the need for adjuvant chemotherapy. However, postoperative immunochemotherapy or cisplatin and vinorelbine were not performed at the patient's request. In the 11 months since surgery and therapy, there have been no signs of recurrence and the condition of the patient is good.

F1G U R E 3 Histopathological examination using hematoxylin–eosin staining (a, b) (bar = 200  $\mu$ m, a) (Bar = 50  $\mu$ m, b) and immunohistochemical staining (c-f). Napsin A (bar = 100  $\mu$ m, c) was negative, while P40 (bar = 100  $\mu$ m, d) and CK5/6 (bar = 100  $\mu$ m, e) were both strongly positive. Squamous cell carcinoma was diagnosed based on these findings. Immunostaining revealed that PD-L1 was expressed on 60% of tumor cells (22C3 clones) (bar = 100  $\mu$ m, f)

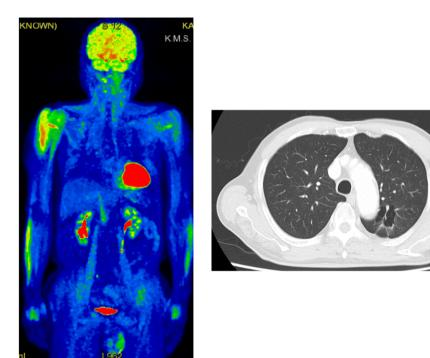

FIGURE 4 <sup>18</sup>F-fluorodeoxyglucose (FDG)-positron emission tomography/computed tomography (PET/CT) after pembrolizumab-based immunochemotherapy. The accumulation of FDG disappeared

# **DISCUSSION**

We encountered a case of inoperable locally advanced squamous cell carcinoma of the lung that became operable with

pembrolizumab-based immunochemotherapy and achieved pathological CR. To the best of our knowledge, case reports of inoperable advanced squamous cell carcinoma that became operable with ICIs and chemotherapy, leading to CR, are extremely rare.

ICI monotherapy or ICIs in combination with chemotherapy have previously been applied to the treatment of patients with inoperable advanced NSCLC, and after the confirmation of tumor reductions, surgery was performed and no tumor cells were detected.<sup>7–11</sup> The present case had more extensive disease and was older than these cases. Although surgery after immunochemotherapy is controversial, it is appropriate because the affected area may be excised and subjected to a histopathological examination. One limitation is that although the abnormal accumulation of FDG in the bilateral supraclavicular fossa lymph nodes was confirmed on FDG-PET/CT before treatment, it was not possible to histopathologically exclude residual tumor cells in the same area because resection was not performed. Therefore, the possibility of residual tumor cells needs to be considered. Furtherpostoperative immunochemotherapy since chemotherapy was not performed at the patient's request, a strict follow-up for metastasis and recurrence is required.

In conclusion, we encountered a case of inoperable locally advanced squamous cell carcinoma of the lung that became operable with pembrolizumab-based immunochemotherapy and achieved pathological CR. ICIs combined with chemotherapy may enable inoperable advanced lung cancer patients to undergo surgery or achieve CR.

## CONFLICT OF INTEREST

The authors declare no conflicts of interest.

### ORCID

Eiji Takeuchi D https://orcid.org/0000-0003-1541-9747

### REFERENCES

- 1. Zhao Z, Gao Y, Xue Q, Gao S, He J. Safety and efficacy of neoadjuvant immune checkpoint inhibitor therapy in patients with resectable nonsmall-cell lung cancer: a systematic review. Target Oncol. 2021;16: 425-34.
- Ahern E, Solomon BJ, Hui R, Pavlakis N, O'Byrne K, Hughes BGM. Neoadjuvant immunotherapy for non-small cell lung cancer: right drugs, right patient, right time? J Immunother Cancer. 2021;9: e002248.

- Reuss JE, Anagnostou V, Cottrell TR, Smith KN, Verde F, Zahurak M, et al. Neoadjuvant nivolumab plus ipilimumab in resectable non-small cell lung cancer. J Immunother Cancer. 2020;8:e001282.
- Cascone T, William WN Jr, Weissferdt A, Leung CH, Lin HY, Pataer A, et al. Neoadjuvant nivolumab or nivolumab plus ipilimumab in operable non-small cell lung cancer: the phase 2 randomized NEO-STAR trial. Nat Med. 2021;27:504-14.
- Provencio M, Nadal E, Insa A, García-Campelo MR, Casal-Rubio J, Dómine M, et al. Neoadjuvant chemotherapy and nivolumab in resectable non-small-cell lung cancer (NADIM): an open-label, multicentre, single-arm, phase 2 trial. Lancet Oncol. 2020;21:1413-22.
- Shu CA, Gainor JF, Awad MM, Chiuzan C, Grigg CM, Pabani A, et al. Neoadjuvant atezolizumab and chemotherapy in patients with resectable non-small-cell lung cancer: an open-label, multicentre, singlearm, phase 2 trial. Lancet Oncol. 2020;21:786-95.
- Kawai H, Saito Y, Demura R, Odaka H, Takahashi S, Takahashi K, et al. Case of advanced pulmonary squamous cell carcinoma cured by resection through preoperative induction of immune checkpoint inhibitor. Thorac Cancer. 2018;9:495-7.
- Lin CP, Sung YC, Lo CY, Yen MH. Pathological complete response of initially inoperable lung squamous cell carcinoma treated by immunochemotherapy: a case report. Asian J Surg. 2020;43:393-5.
- Zheng Y, Zhu W, Huang X, Lin D, Lin Y. Neoadjuvant immunotherapy combined with chemotherapy for locally advanced squamous cell lung carcinoma: a case report and literature review. Open Life Sci. 2021;16:838-44.
- Saito S, Toyokawa G, Momosaki S, Kozuma Y, Shoji F, Yamazaki K, et al. Dramatic response to pembrolizumab with chemotherapy followed by salvage surgery in a lung cancer patient. Thorac Cancer. 2021;12:2217-20.
- Chen T, Ning J, Campisi A, Dell'Amore A, Ciarrocchi AP, Li Z, et al. Neoadjuvant PD-1 inhibitors and chemotherapy for locally advanced NSCLC: a retrospective study. Ann Thorac Surg. 2021;26:S0003-4975 (21)00567-1
- 12. Garon EB, Rizvi NA, Hui R, Leighl N, Balmanoukian AS, Eder JP, et al. Pembrolizumab for the treatment of non-small-cell lung cancer. N Engl J Med. 2015;372:2018-28.
- Herbst RS, Baas P, Kim DW, Felip E, Pérez-Gracia JL, Han JY, et al. Pembrolizumab versus docetaxel for previously treated, PD-L1-positive, advanced non-small-cell lung cancer (KEYNOTE-010): a randomised controlled trial. Lancet. 2016;387:1540-50.
- Reck M, Rodriguez-Abreu D, Robinson AG, Hui R, Csőszi T, Fülöp A, et al. Pembrolizumab versus chemotherapy for PD-L1-positive non-small-cell lung cancer. N Engl J Med. 2016;375: 1823-33.
- Gandhi L, Rodriguez-Abreu D, Gadgeel S, Esteban E, Felip E, De Angelis F, et al. Pembrolizumab plus chemotherapy in metastatic non-small-cell lung cancer. N Engl J Med. 2018;378:2078-92.
- Paz-Ares L, Luft A, Vicente D, Tafreshi A, Gümüş M, Mazières J, et al. Pembrolizumab plus chemotherapy for squamous non-small-cell lung cancer. N Engl J Med. 2018;379:2040-51.

How to cite this article: Okano Y, Kunishige M, Kondo Y, Kadota N, Morishita A, Naruse K, et al. Dramatic response to immunochemotherapy followed by salvage surgery in an elderly lung cancer patient. Thorac Cancer. 2022;13:510-13. https://doi.org/10. 1111/1759-7714.14293